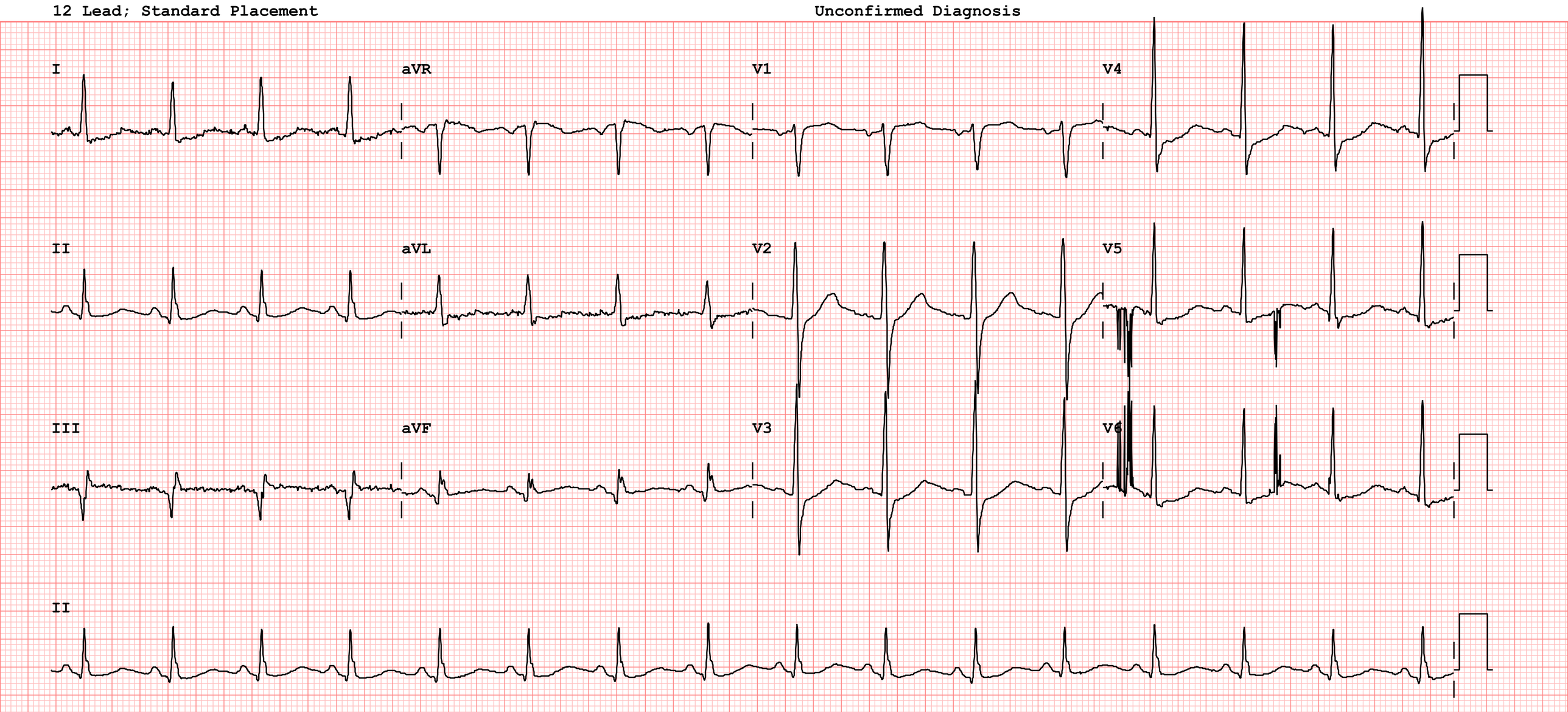
ANUMANDLA RAM REDDY 24/09/2021 18:41:19

65 Years Male SRINIVASA HEART CENTRE,HNK,WGL.

Rate	94	. SINUS TACHYCARDIA.....rate> 99
RR	638	. VENTRICULAR PREMATURE COMPLEX.....V complex w/ short R-R interval
PR	139	. INFERIOR INFARCT, OLD.....Q >35mS, II III aVF
QRSD	114	. LATERAL LEADS ARE ALSO INVOLVED.....lat Q or ST-T abnormalities
QT	485	. PROLONGED QT INTERVAL.....QTc >500mS
QTcB	607	
QTcF	563	
--AXIS--		
P	51	
QRS	20	
T	69	

- ABNORMAL ECG -

12 Lead; Standard Placement Unconfirmed Diagnosis



Device: Speed: 25 mm/sec Limb: 10 mm/mV Chest: 10.0 mm/mV F 60~ 0.15-150 Hz 100B CL P?